JRAAS

Special Issues in Medicine & Surgery

www.internationalmedicalpublishing.com



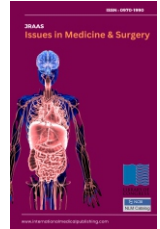

Research Article

Section: General Surgery

A Clinical Study on Appendicular Perforation and its Management

Dr. Bijit Gogoi ^{*1} & Dr. Anirvan Gautam¹

¹Department of General Surgery, Jorhat Medical College and Hospital, Jorhat, Assam, India

HIGHLIGHTS

- Complex cases require multidisciplinary treatment approaches.
- Surgical errors can lead to severe consequences.
- Postoperative infections demand careful monitoring and care.
- Managing chronic conditions during surgery is challenging.
- Advances in minimally invasive techniques improve outcomes.

ARTICLE INFO

Handling Editor: Dr. Sandeep Singh

Key Words:

Appendicular perforation
Acute appendicitis
Delayed presentation
Postoperative complications

ABSTRACT

Introduction: Appendicular perforation (AP) is a severe complication of acute appendicitis, associated with significant morbidity and mortality. This study aims to evaluate the clinical profile, intraoperative findings, and postoperative complications in patients with appendicular perforation. **Aim and Objective:** To analyse the prevalence, clinical presentation, surgical outcomes, and complications of appendicular perforation compared to nonperforated appendicitis. **Materials & Methods:** A prospective study was conducted over one year, including 90 patients diagnosed and surgically managed for acute appendicitis and its complications. Data on demographic details, clinical features, intraoperative findings, and postoperative outcomes were collected and analysed statistically. **Results:** Out of 90 patients, 25 (27.8%) had appendicular perforation, with a male predominance (76%, $p=0.04$). Appendicular perforation was most prevalent in children aged 0–10 years (46.15%) and adults 50 years (40%). Late presentation (≥ 72 hours) was observed in 88% of perforation cases ($p=0.02$). Fever was significantly more common in perforation cases (72%) than nonperforated appendicitis (41.5%, $p=0.0096$). The distal third of the appendix was the most common perforation site (56%). Postoperative complications, including surgical site infection (28%, $p=0.01$) and prolonged ileus (16%, $p=0.027$), were higher in perforation cases, with a median hospital stays of six days. **Conclusion:** Appendicular perforation predominantly affects males, extremes of age, and those with delayed presentations. It is associated with higher rates of fever, distal appendix perforation, and postoperative complications, including infections and ileus. Prompt diagnosis and management are crucial to reducing morbidity.

*Corresponding Author: Dr. Bijit Gogoi, E-mail: gautamanirvan@gmail.com

Article History: Received 05 December 2024; Received in Revised form 22 December 2024; Accepted 07 January 2025

How To Cite: Bijit Gogoi & Anirvan Gautam, A Clinical Study on Appendicular Perforation and its Management. *JRAAS: Special Issues in Medicine & Surgery*;2025,40(1),1-8

INTRODUCTION

Acute appendicitis is one of the most common causes of abdominal pain requiring emergency surgical intervention. It results from obstruction of the appendix, commonly due to fecaliths, lymphoid hyperplasia, or other less frequent causes like tumors [1]. This obstruction increases intraluminal pressure, disrupts blood flow, and facilitates bacterial invasion, leading to inflammation. Without timely management, the condition can progress to ischemia, gangrene, and perforation [2]. Appendicitis affects people of all ages but is most prevalent in the second and third decades of life. Although advances in surgical care have significantly reduced mortality, appendicitis remains a condition with substantial risks, particularly in cases of delayed diagnosis or treatment, where complications such as perforation are more likely [3].

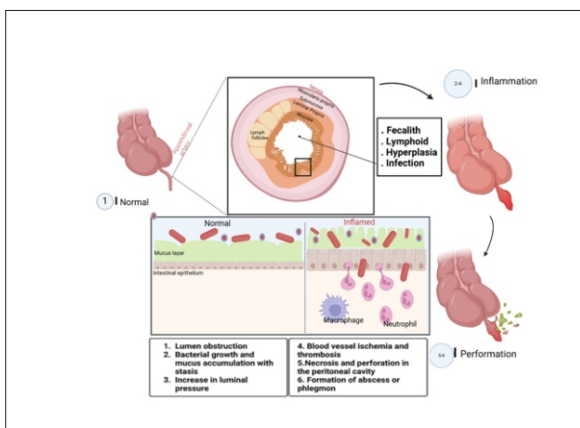

Figure 1: Pathophysiology of Appendicitis
(Image Courtesy: Echevarria, *et al.*, 2023)

Appendicular perforation is a severe complication, occurring in about 20-30% of appendicitis cases. This rate can vary depending on factors like access to healthcare and early recognition of symptoms. Perforation allows the contents of the appendix to spill into the abdominal cavity, leading to localized or diffuse peritonitis, abscess formation, or sepsis [4]. Delays in diagnosis are a common cause of perforation and are more likely in populations such as young children, older adults, and those with atypical presentations. These delays often stem from the nonspecific nature of symptoms or a lack of access to timely medical care. Once perforation occurs, the severity of the condition escalates, requiring more intensive management and resulting in worse outcomes compared to nonperforated appendicitis [5].

Patients with appendicular perforation face a significantly increased risk of complications and prolonged recovery periods. Surgical management is typically more complex, often requiring open surgery rather than the minimally invasive laparoscopic approach used in uncomplicated cases [6]. Additionally, perforated appendicitis frequently necessitates

drainage of intraabdominal abscesses and peritoneal lavage, along with extended courses of antibiotics. These cases also carry a higher risk of postoperative complications such as wound infections, bowel obstruction, or recurrent abscess information [7]. As a result, patients with perforation tend to have longer hospital stays, require more intensive monitoring, and are more likely to be readmitted for related issues. The associated healthcare burden is substantial, with increased costs and resource demands on surgical teams, radiologists, and infectious disease specialists [8].

The clinical and diagnostic challenges of appendicular perforation further complicate its management. The presentation of perforated appendicitis often lacks the classic symptoms seen in nonperforated cases. While early appendicitis typically presents with right lower quadrant pain, fever, and nausea, perforation can manifest as diffuse abdominal pain or even vague discomfort [9]. This variability is particularly pronounced in children, older adults, and pregnant women, where the signs may be masked or attributed to other conditions. Laboratory findings such as elevated white blood cell counts or inflammatory markers like CRP are helpful but not definitive [10]. Imaging modalities like CT scans and ultrasounds are valuable diagnostic tools, yet their sensitivity may be limited in certain populations, such as obese patients or those with significant bowel gas. These diagnostic hurdles can lead to delays in identifying perforation, thereby increasing morbidity [11].

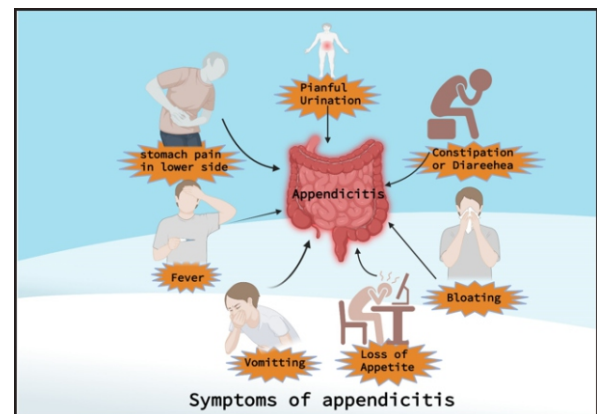

Figure 2: Symptoms of Appendicitis

Management of perforated appendicitis poses additional challenges. Patients with delayed presentation often require more extensive surgical procedures, such as open laparotomy, which is associated with greater morbidity than laparoscopic appendectomy. In some cases, particularly where there is severe inflammation or contamination, an initial nonoperative approach may be employed, involving antibiotics and drainage of abscesses, followed by interval appendectomy at a later stage [12]. This approach, while necessary in specific scenarios, prolongs the overall treatment course and increases the likelihood of complications. Perforation also necessitates the use

of broad-spectrum antibiotics for extended durations, heightening the risk of adverse drug reactions and antibiotic resistance [13].

Understanding the distinctions between perforated and nonperforated appendicitis is crucial for optimizing patient outcomes. Nonperforated appendicitis, when diagnosed promptly, typically has a straightforward clinical course. Laparoscopic appendectomy is the treatment of choice, offering quick recovery, low complication rates, and shorter hospital stays [14]. In contrast, perforated appendicitis signifies a more advanced stage of the disease, with systemic inflammatory responses and a higher risk of severe complications. These differences underscore the importance of early recognition and timely intervention to prevent progression to perforation [15].

In addition to clinical implications, the economic and public health impacts of appendicular perforation are significant. Patients with perforation often face longer recovery periods and reduced quality of life during and after treatment. From a healthcare systems perspective, these cases consume more resources, including operating room time, prolonged hospital admissions, and postoperative care requirements [16]. Public health initiatives aimed at educating populations about the early symptoms of appendicitis and encouraging prompt medical attention could play a vital role in reducing the incidence of perforation. Improving access to health care, especially in resource-limited settings, is another critical step in addressing this issue [17].

The pathophysiological differences between perforated and nonperforated appendicitis highlight the need for tailored approaches to management. While early-stage appendicitis can often be treated successfully with minimal intervention, perforation necessitates a more aggressive and multidisciplinary approach [18]. Recognizing these differences enables clinicians to provide targeted care, minimize complications, and improve overall patient outcomes. Early detection and intervention remain the cornerstone of successful management, emphasizing the importance of patient education, streamlined diagnostic pathways, and timely surgical intervention [19].

Delayed diagnosis or treatment of appendicular pathologies, particularly appendicitis, significantly affects patient outcomes. When treatment is delayed, the condition often progresses to perforation, leading to a cascade of complications [20]. These complications include the spread of infection within the peritoneal cavity, resulting in localized or generalized peritonitis. Such an advanced stage of disease increases the likelihood of intraabdominal abscess formation, systemic sepsis, and adhesions [21]. Patients with compromised immunity, such as the elderly or those with chronic illnesses,

are at heightened risk of severe complications, including septic shock and multiorgan failure. Mortality rates in perforated appendicitis cases are markedly higher compared to uncomplicated cases, a stark reminder of the critical importance of timely intervention [22].

Delays in diagnosis and treatment also result in prolonged hospitalization. Managing advanced appendicular perforation often requires intensive care, intravenous antibiotics, and multiple surgical interventions [23]. Patients typically need extended recovery times due to systemic inflammation and the complications associated with more invasive surgeries. This not only affects the patient's physical well-being but also leads to a significant emotional and psychological toll, as prolonged stays in medical facilities disrupt normal life [24]. For healthcare systems, the prolonged use of hospital resources and the need for specialized care escalate overall costs. Financial burdens on patients and families are particularly severe in resource-limited settings, where advanced care may already be financially draining [25].

Perforated appendicitis presents unique challenges compared to routine appendicitis, often requiring advanced surgical procedures such as open surgery or abscess drainage. These interventions carry a heightened risk of complications, including infection at the surgical site, delayed recovery of normal bowel function, and long-term issues like adhesions that may obstruct the bowel [26]. Patients with perforation also face increased risks of systemic complications, such as respiratory distress or blood clots, due to the severity of the condition and the invasive nature of treatment. The financial impact is significant, involving costs for extended hospital stays, intensive care, advanced imaging, and prolonged antibiotic use, placing a strain on both patients and healthcare systems [27].

Addressing appendicitis promptly is key to avoiding progression to perforation. Early diagnosis enables less invasive treatments like laparoscopic surgery, which is associated with faster recovery, shorter hospital stays, and fewer complications. Swift intervention also minimizes inflammation, reducing the risk of severe infections like sepsis or abscess formation [28]. Economically, early care reduces the need for intensive resources and allows patients to return to daily activities sooner, alleviating financial and social burdens. Timely and effective treatment of appendicitis not only improves outcomes and quality of life but also reduces healthcare costs, emphasizing the importance of early recognition and intervention [29]. This study aims to compare the clinical profiles, intraoperative findings, and postoperative complications between patients with appendicular perforation and those with nonperforated appendicitis. By analyzing these differences, the study seeks to identify patterns that may aid in early diagnosis, improve surgical outcomes, and reduce complications. The findings are expected to provide valuable insights

into the progression of appendicitis and its management, contributing to better treatment strategies and improved patient care for this common yet potentially serious condition.

MATERIALS & METHODS

A prospective observational Surgery, Jorhat Medical College and Hospital, Assam, from 1st March 2023 to 29th February 2024, involving 90 patients. The study included all cases of acute appendicitis, appendicular perforation, and their complications that required surgical management. Patients managed conservatively or treated non surgically were excluded to maintain uniformity in the data analysis. The objective of the study was to evaluate the clinical presentations, surgical outcomes, and postoperative complications associated with these conditions, providing valuable insights into their management and prognosis. This structured approach ensured a focused analysis of surgical interventions.

RESULTS

The table compares characteristics between patients with appendicular perforation (n=25) and nonperforated appendicitis (n=65). Male sex and delayed presentation (>72 hours) are significantly associated with perforation (p=0.04 and p=0.02, respectively). Diabetes mellitus and hypertension are not significantly different between the groups (p=0.83 and p=0.96, respectively). These findings suggest that gender and delayed presentation may contribute to higher rates of appendicular perforation, while comorbidities like diabetes and hypertension show no significant association with perforation in this sample.

Table 1: Comparison of Clinical and Demographic Characteristics in Appendicular Perforation and Nonperforated Appendicitis

Characteristic	Appendicular Perforation (N=25)	Nonperforated Appendicitis (N=65)	p-Value
Male Sex	19	34	0.04
Delayed Presentation (>72 Hours)	22	41	0.02
Diabetes Mellitus	1	2	0.83
Hypertension	2	5	0.96

Table 2: Comparison of Clinical Features in Appendicular Perforation and Nonperforated Appendicitis

Clinical Features	Appendicular Perforation (N=25)	Nonperforated Appendicitis (N=65)	p-Value
Migratory Pain	10	25	0.89
Anorexia	14	30	0.40
Nausea	12	28	0.67
Vomiting	9	21	0.74
Localized RLQ Pain	21	57	0.64
Fever	18	27	0.0096
Dysuria	3	7	0.87
Diarrhea	2	5	0.96
Constipation	4	9	0.79
Tachycardia	17	42	0.76
Tenderness At McBurney Point	25	63	0.38
Rebound Tenderness	25	51	0.012
Raised TLC (>11000/UI)	22	53	0.46

The table compares clinical features between appendicular perforation (n=25) and nonperforated appendicitis (n=65). Fever (p=0.0096) and rebound tenderness (p=0.012) are significantly associated with perforation. Other symptoms, including migratory pain, anorexia, nausea, vomiting, localized RLQ pain, tachycardia, tenderness at McBurney's point, and raised TLC, show no significant difference (p>0.05). These results highlight fever and rebound tenderness as potential indicators of perforation, while most clinical features occur similarly in both groups.

Table 3: Distribution of Perforation Sites in Appendicitis Cases

Site Of Perforation	Number of Cases	Percentage (%)
Proximal Third	8	32
Middle Third	3	12
Distal Third	14	56

The table presents the distribution of perforation sites in appendicitis cases. The distal third is the most common site, accounting for 56% of cases (n=14), followed by the proximal third at 32% (n=8). The middle third is the least affected, with only 12% of cases (n=3). This highlights the distal third as the predominant site of perforation.

Table 4: Comparison of Postoperative Complications in Appendicular Perforation and Nonperforated Appendicitis

Postoperative Complications	Appendicular Perforation	Nonperforated Appendicitis	p-Value
Postoperative complications present	10	5	0.002
Surgical site infections	7	5	0.01
Prolonged postoperative ileus	4	2	0.027
Postoperative chest complications	3	3	0.21
Gastrointestinal bleeding	1	0	0.10
Intraabdominal abscess	1	0	0.10

The table compares postoperative complications between appendicular perforation and nonperforated appendicitis cases. Complications, including surgical site infections (p=0.01) and prolonged postoperative ileus (p=0.027), are significantly more common in perforation cases. Overall postoperative complications are also higher in perforated cases (p=0.002). Postoperative chest complications, gastrointestinal bleeding, and intraabdominal abscess show no significant difference (p>0.05). This highlights a higher complication risk in perforated appendicitis.

Table 5: Comparison of Median Length of Hospital Stay in Appendicular Perforation and Nonperforated Appendicitis

Median Length of Hospital Stay (In Days)	Appendicular Perforation	Nonperforated Appendicitis
	6	4

The table compares the median length of hospital stay between patients with appendicular perforation and nonperforated appendicitis. Patients with appendicular perforation have a longer median hospital stay of 6 days, compared to 4 days for those

with nonperforated appendicitis. This indicates that perforation is associated with a prolonged hospitalization period, likely due to increased severity and postoperative complications.

DISCUSSION

Among the 90 patients studied, 25 had appendicular perforation, while the remaining 65 had nonperforated appendicitis. A strong male predominance was observed in appendicular perforation cases, with 76% being males and 24% females ($p=0.04$). Barreto SG et al., reported a male to female ratio of 1:1.19 in nonperforated appendicitis and 1:0.47 in appendicular perforation, highlighting a significantly higher risk for males ($p<0.001$). Similarly, Kidwai et al., reported a male-to-female ratio of 1.9:1 for appendicular perforation cases [30, 31].

The prevalence of appendicular perforation was highest among patients aged 0–10 years (46.15%) and those older than 50 years (40%). Anandaravi BN et al., reported an incidence of 58.33% in patients over 50 years of age and 33.33% in those aged 41–50 years, concluding that age above 40 years is strongly associated with appendicular perforation ($p<0.001$). Similarly, Ahmad T et al., observed higher incidences at the extremes of age, with 46.15% in 0–10 years and 56.61% in those over 40 years, reinforcing the significant association of age with appendicular perforation ($p<0.001$) [32, 33].

In our study, 88% of patients with appendicular perforation presented more than 72 hours after symptom onset ($p=0.02$). Similarly, Anandaravi et al., reported that 77.41% of patients with a delayed presentation of over 72 hours had appendicular perforation. Hakim SMA et al. also found that 86% of patients with a prehospital delay of over 48 hours who underwent emergency appendectomy had perforated appendicitis. These findings highlight the impact of delayed presentation on the risk of perforation [32, 34].

In this study, the distal third of the appendix was the most common site of perforation (56%), while the middle third was the least common (12%). These findings align with those of Kidwai R et al., who reported that among patients with a perforated appendix, 58.08% had perforation at the tip, 29.72% at the base, and 12.16% at the middle third. Similarly, Mounica A et al., in a case series of 20 patients, observed perforations in the mid-third in 50% of cases, the tip in 25%, and the proximal third in 25% [31, 35].

Postoperative complications were noted in 40% of appendicular perforation cases and 7.7% of non-perforated appendicitis cases ($p=0.002$). Surgical site infections occurred in 28% of appendicular perforation cases compared to 7.7% of nonperforated appendicitis cases ($p=0.01$). Prolonged postoperative ileus was observed in 16% of patients with appendicular perforation and 3.07% with nonperforated

appendicitis ($p=0.027$). Similarly, Sirikurnpiboon S et al., reported postoperative complications in 33% of appendicular perforation cases and 12.6% of nonperforated appendicitis cases ($p<0.001$). Surgical site infections were observed in 18.4% of appendicular perforation cases and 3.9% of nonperforated appendicitis cases ($p=0.001$). Pneumonia occurred in 15.5% of appendicular perforation cases and 6.8% of nonperforated cases ($p=0.046$). Gastrointestinal bleeding was reported in 2 cases of appendicular perforation, while none occurred in the nonperforated group ($p=0.498$) [36].

Kidwai et al., reported a postoperative complication rate of 28.37% in patients with appendicular perforation, with surgical site infection being the most common complication, observed in 25.67% of cases. Respiratory complications and postoperative ileus were reported in 16.21% and 12.16% of cases, respectively, while intraabdominal abscess occurred in 9.45% of cases [31].

The median length of hospital stay in this study was 6 days for appendicular perforation and 4 days for nonperforated appendicitis. Similarly, Sirikurnpiboon S et al., reported a median hospital stay of 8 days for perforated appendicitis and 4 days for nonperforated appendicitis. Ahmad T et al. documented a mean hospital stay of 7 days for perforated appendicitis, ranging from 4 to 20 days. Emektar E et al., also reported a median hospital stay of 6 days for perforated appendicitis and 4 days for nonperforated appendicitis [33, 36, 37].

CONCLUSION

Appendicular perforation is more common in males, at the extremes of age, and in patients with delayed hospital presentation. Pain localized to the right lower quadrant of the abdomen is the most common clinical feature in both appendicular perforation and nonperforated appendicitis, while fever is more frequently observed in perforation cases. The distal third of the appendix is the most common site of perforation. Postoperative complications, particularly surgical site infections and prolonged postoperative ileus, are more common in appendicular perforation. Additionally, appendicular perforation is associated with longer hospital stays compared to nonperforated appendicitis, reflecting its greater severity.

LIMITATIONS & FUTURE PERSPECTIVES

The study was limited by its single-centre design, relatively small sample size, and short duration, which may restrict generalizability. Future research could focus on multicentre studies with larger cohorts to validate findings, evaluate long-term outcomes, and explore innovative diagnostic and management strategies for appendicular perforation, improving patient prognosis and reducing complications.

CLINICAL SIGNIFICANCE

Timely detection and management of acute appendicitis are crucial to prevent perforation, reducing morbidity and mortality. The study identifies high-risk groups, such as males and

individuals at age extremes, highlighting the need for targeted preventive strategies and clinical vigilance. Delayed presentation significantly increases perforation risk, underscoring the importance of early healthcare access and awareness campaigns. Postoperative complications, including surgical site infections and prolonged ileus, emphasize the need for thorough preoperative risk assessment and tailored postoperative care. Recognizing the distal third of the appendix as the most common perforation site aids surgeons in effective intraoperative planning and management.

ABBREVIATIONS

APM - Appendicular Perforation Management
 ACSAP - A Clinical Study on Appendicular Perforation
 AAP - Acute Appendicular Perforation
 APCS - Appendicular Perforation
 MAP - Management of Appendicular Perforation

AUTHOR INFORMATION

- Dr. Bijit Gogoi: Associate Professor
- Dr. Anirvan Gautam: Postgraduate Trainee

AUTHOR CONTRIBUTIONS

All authors significantly contributed to the study conception and design, data acquisition, or data analysis and interpretation. They participated in drafting the manuscript or critically revising it for important intellectual content, consented to its submission to the current journal, provided final approval for the version to be published, and accepted responsibility for all aspects of the work. Additionally, all authors meet the authorship criteria outlined by the International Committee of Medical Journal Editors (ICMJE) guidelines.

ATTRIBUTION

For Figure 1: Echevarria S, Rauf F, Hussain N, et al. (April 02, 2023) Typical and Atypical Presentations of Appendicitis and Their Implications for Diagnosis and Treatment: A Literature Review. *Cureus* 15(4): e37024. DOI 10.7759/cureus.37024

CONFLICT OF INTEREST

Authors declared that there is no conflict of interest.

FUNDING

None

ETHICAL APPROVAL & CONSENT TO PARTICIPATE

All necessary consent & approval was obtained by authors.

CONSENT FOR PUBLICATION

All necessary consent for publication was obtained by authors.

DATA AVAILABILITY

All data generated and analyzed are included within this

research article. The datasets utilized and/or analyzed in this study can be obtained from the corresponding author upon a reasonable request.

USE OF ARTIFICIAL INTELLIGENCE (AI) & LARGE LANGUAGE MODEL (LLM)

The authors confirm that no AI & LLM tools were used in the writing or editing of the manuscript, and no images were altered or manipulated using AI & LLM.

PUBLISHER'S NOTE

All statements made in this article are the sole responsibility of the authors and do not necessarily reflect the views of the publisher, editors, or reviewers. The journal maintains a neutral stance regarding jurisdictional claims in institutional affiliations presented in published work.

REFERENCES

1. Bhangu A, Søreide K, Di Saverio S, Assarsson JH, Drake FT. Acute appendicitis: modern understanding of pathogenesis, diagnosis, and management. *The Lancet*. 2015 Sep 26; 386(10000):1278-87.
2. Becker F, Yi P, Al-Kofahi M, Ganta VC, Morris J, Alexander JS. Lymphatic dysregulation in intestinal inflammation: new insights into inflammatory bowel disease pathomechanisms. *Lymphology*. 2014 Aug 7;47(1):3-27. inflammation: new insights into inflammatory bowel disease pathomechanisms. *Lymphology*. 2014 Aug 7;47(1):3-27.
3. Di Saverio S, Podda M, De Simone B, Ceresoli M, Augustin G, Gori A, Boermeester M, Sartelli M, Coccolini F, Tarasconi A, de' Angelis N. Diagnosis and treatment of acute appendicitis: 2020 update of the WSES Jerusalem guidelines. *World journal of emergency surgery*. 2020 Dec;15:1-42.
4. Omari AH, Khammash MR, Qasaimeh GR, Shammari AK, Yaseen MK, Hammori SK. Acute appendicitis in the elderly: risk factors for perforation. *World Journal of Emergency Surgery*. 2014 Dec;9:1-6.
5. Papandria D, Goldstein SD, Rhee D, Salazar JH, Arlikar J, Gorgy A, Ortega G, Zhang Y, Abdullah F. Risk of perforation increases with delay in recognition and surgery for acute appendicitis. *Journal of Surgical research*. 2013 Oct 1;184(2):723-9.
6. Mack D, Rust GS, Baltrus P, Moore B, Sow C, Patel V, Thomas D. Using appendiceal perforation rates to measure impact of a disaster on healthcare system effectiveness. *Southern medical journal*. 2013 Jan;106(1):82.
7. Hussain MA, Al Laham RY, Alanazi HT, Alanazi TA, Alshammari RA, Alrawaili BD. Updates on the Causes, Diagnosis, and Management of Peritoneal Abscesses: A Systematic Review. *Cureus*. 2023 Nov;15(11).
8. Lohsirivat V. Colonoscopic perforation: incidence, risk factors, management and outcome. *World journal of gastroenterology: WJG*. 2010 Jan 1;16(4):425.

9. Wray CJ, Kao LS, Millas SG, Tsao K, Ko TC. Acute appendicitis: controversies in diagnosis and management. *Curr Probl Surg*. 2013 Feb 1;50(2):54-86.
10. Savarirayan R, Ireland P, Irving M, Thompson D, Alves I, Baratela WA, Betts J, Bober MB, Boero S, Briddell J, Campbell J. International Consensus Statement on the diagnosis, multidisciplinary management and lifelong care of individuals with achondroplasia. *Nature Reviews Endocrinology*. 2022 Mar;18(3):173-89.
11. Machann J, Horstmann A, Born M, Hesse S, Hirsch FW. Diagnostic imaging in obesity. *Best practice & research Clinical endocrinology & metabolism*. 2013 Apr 1;27(2):261-77.
12. Echevarria S, Rauf F, Hussain N, Zaka H, Ahsan N, Broomfield A, Akbar A, Khawaja UA. Typical and atypical presentations of appendicitis and their implications for diagnosis and treatment: a literature review. *Cureus*. 2023 Apr;15(4).
13. Schmoll HJ, Van Cutsem E, Stein AE, Valentini V, Glimelius B, Haustermans K, Nordlinger B, Van de Velde CJ, Balmana J, Regula J, Nagtegaal ID. ESMO Consensus Guidelines for management of patients with colon and rectal cancer: a personalized approach to clinical decision making. *Annals of oncology*. 2012 Oct 1;23(10): 2479-516.
14. Gerard RR, Kielhorn BA, Petersen B, Mullard AJ, McCahill LE. Post-operative management of perforated appendicitis: can clinical pathways improve outcomes?. *The American Journal of Surgery*. 2018 Apr 1;215(4):593-8.
15. Andersson M, Kolodziej B, Andersson RE, Andersson RE, Andersson M, Eriksson T, Ramsing A, Westman L, Björkman J, Håkansson HO, Lundström T. Randomized clinical trial of Appendicitis Inflammatory Response score based management of patients with suspected appendicitis. *Journal of British Surgery*. 2017 Oct; 104(11):1451-61.
16. Baxter KJ, Nguyen HT, Wulkan ML, Raval MV. Association of health care utilization with rates of perforated appendicitis in children 18 years or younger. *JAMA surgery*. 2018 Jun 1;153(6):544-50.
17. England MJ, Liverman CT, Schultz AM, Strawbridge LM. Epilepsy across the spectrum: Promoting health and understanding.: A summary of the Institute of Medicine report. *Epilepsy & Behavior*. 2012 Oct 1;25(2):266-76.
18. Gaskill CE, Simianu VV, Carnell J, Hippe DS, Bhargava P, Flum DR, Davidson GH. Use of computed tomography to determine perforation in patients with acute appendicitis. *Current problems in diagnostic radiology*. 2018 Jan 1;47(1):6-9.
19. Ogrinc GS. Fundamentals of health care improvement: a guide to improving your patient's care. Joint Commission Resources; 2012.
20. Ingraham AM, Cohen ME, Bilimoria KY, Ko CY, Hall BL, Russell TR, Nathens AB. Effect of delay to operation on outcomes in adults with acute appendicitis. *Archives of Surgery*. 2010 Sep 1;145(9):886-92.
21. Gaballah AH, Algazzar M, Kazi IA, Badawy M, Guys NP, Mohamed EA, Sammon J, Elsayes KM, Liu PS, Heller M. The peritoneum: anatomy, pathologic findings, and patterns of disease spread. *RadioGraphics*. 2024 Aug 1;44(8):e230216.
22. Pawelec G, Goldeck D, Derhovanessian E. Inflammation, ageing and chronic disease. *Current opinion in immunology*. 2014 Aug 1;29:23-8.
23. Rojas-García A, Turner S, Pizzo E, Hudson E, Thomas J, Raine R. Impact and experiences of delayed discharge: A mixed-studies systematic review. *Health Expectations*. 2018 Feb;21(1):41-56.
24. Watt DG, Horgan PG, McMillan DC. Routine clinical markers of the magnitude of the systemic inflammatory response after elective operation: a systematic review. *Surgery*. 2015 Feb 1;157(2):362-80.
25. Kaplan RS, Porter ME. How to solve the cost crisis in health care. *Harv Bus Rev*. 2011 Sep 1;89(9):46-52.
26. Teng TZ, Thong XR, Lau KY, Balasubramaniam S, Shelat VG. Acute appendicitis—advances and controversies. *World Journal of Gastrointestinal Surgery*. 2021 Nov 11;13(11): 1293.
27. Tarasconi A, Coccolini F, Biffl WL, Tomasoni M, Ansaloni L, Picetti E, Molino S, Shelat V, Cimbani S, Weber DG, Abu-Zidan FM. Perforated and bleeding peptic ulcer: WSES guidelines. *World journal of emergency surgery*. 2020 Dec;15:1-24.
28. Shikha A, Kasem A. Decoding Pediatric Appendicitis: Unraveling Complexity with Artificial Intelligence and Evolving Management Insights.
29. Vanholder R, Annemans L, Brown E, Gansevoort R, Gout Zwart JJ, Lameire N, Morton RL, Oberbauer R, Postma MJ, Tonelli M, Biesen WV. Reducing the costs of chronic kidney disease while delivering quality health care: a call to action. *Nature Reviews Nephrology*. 2017 Jul;13(7):393-409.
30. Barreto SG, Travers E, Thomas T, Mackillop C, Tiong L, Lorimer M, William R. Acute perforated appendicitis : An analysis of risk factors to guide surgical decision making. *Indian J Med Sci* 2010; 64:58-65.
31. Kidwai R, Sharma A. Acute perforated appendicitis: clinical profile and analysis of risk factors. *Journal of Nepal gunj Medical College*, 2018. JNGMC Vol. 16 No. 2 December 2018.
32. Anandaravi BN; Ramaswami B. Appendicular Perforation

and its contributing factors. Int Surg J 2017 Jun; 4(6):2007-2009.

33. Tanveer Ahmad, & Zulfiqar Ali. (1). PERFORATED APPENDIX: CONTRIBUTING FACTORS. Journal of University Medical & Dental College, 1(2), 11-16.
34. Hakim SMA, Sarkar MH, & Chowdhury MRS(2018). Risk Factors of Perforation of Appendix and Unfavorable Outcomes in Delayed Presentation of Acute Appendicitis.: A Cross-Sectional Analysis. TAJ: Journal of Teachers Association, 30(1),42-48.
35. Dr. Alla Mounica, Dr. S.Krishna Reddy, Dr.Kanna Chandra Varma, Dr. Rapaka Ashok Reddy, "A Clinical Study of Appendicular Perforation". International Journal of Scientific Research in Science and Technology (IJSRST). Online ISSN : 2395-602X. Print ISSN : 2395-6011. Volume 10 Issue 1. Pp.13-17, January-February 2023.
36. Siripong sirikurnpiboon; Suparat Amornpor-nchareon. Factors associated with perforated appendicitis in Elderly Patients in a tertiary care hospital. Surgery Research and Practice. Volume 2015, Article ID 847681
37. Emektar E, Dagar S, Gunsay RH, Uzunosmanoglu H, Bulus H. Determination of factors associated with perforation in patients with geriatric acute appendicitis. Ulus Travma Acil Cerrahi Derg 2022;28:33-38